ESTRATTA

Ly An



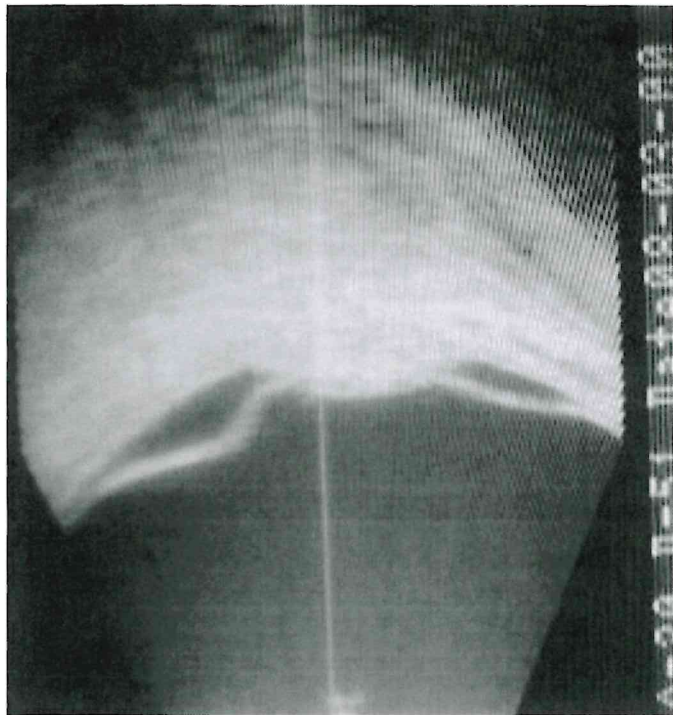

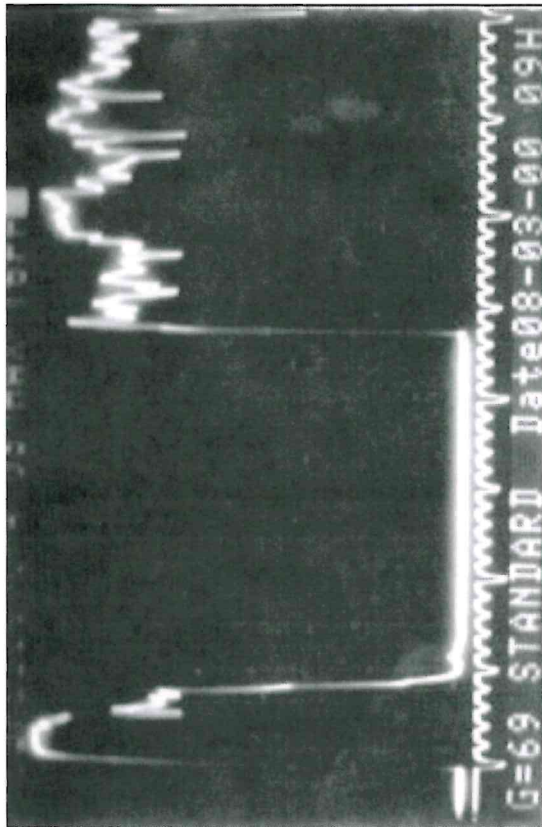

Caso B

Domanda 3



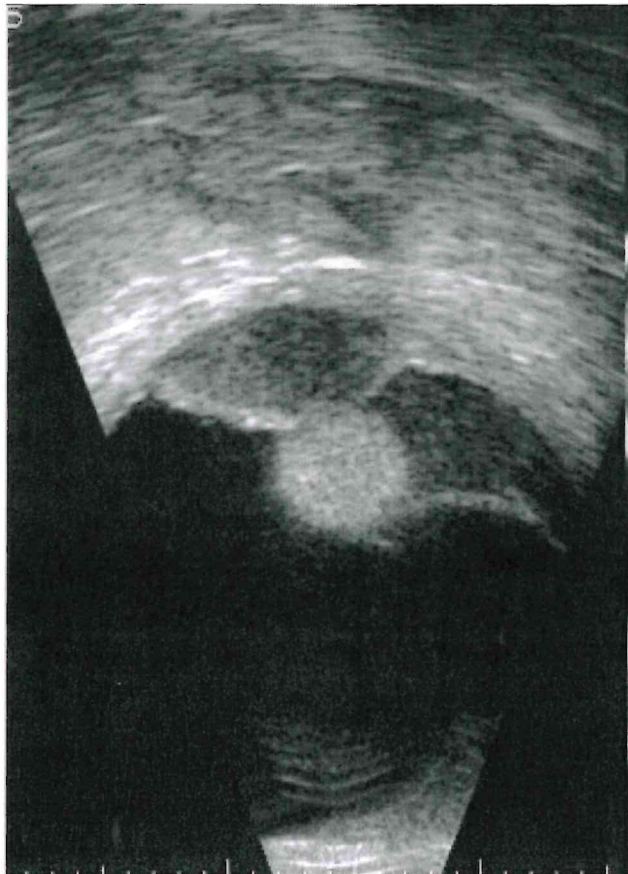

Caso A



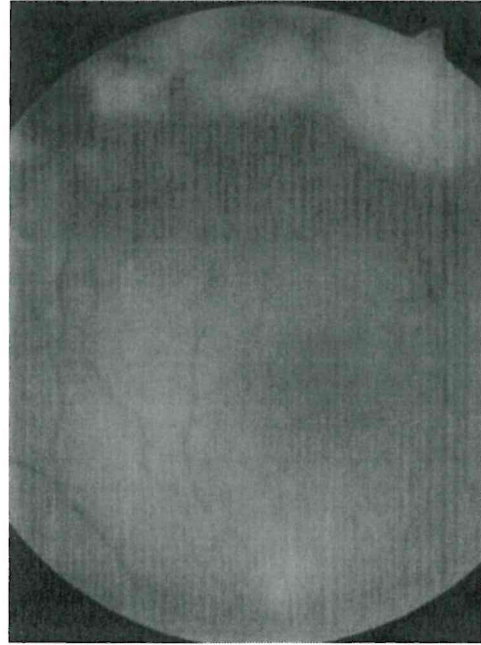

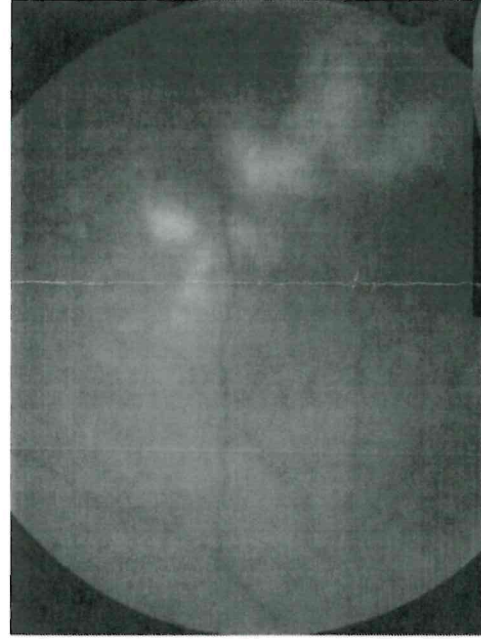

Domanda 1



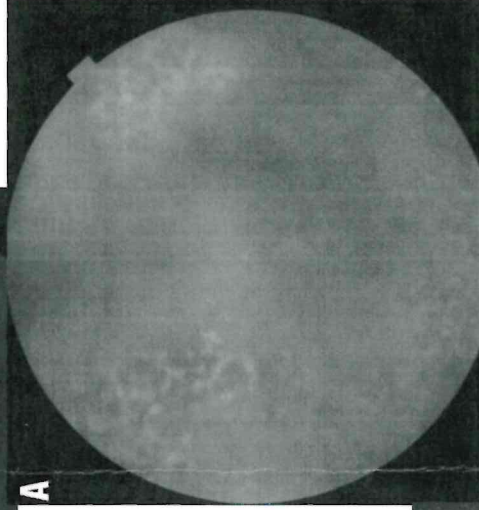

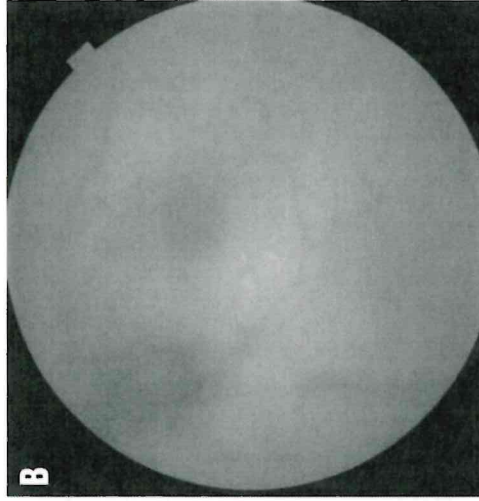

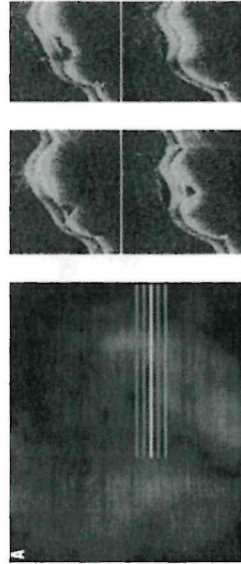

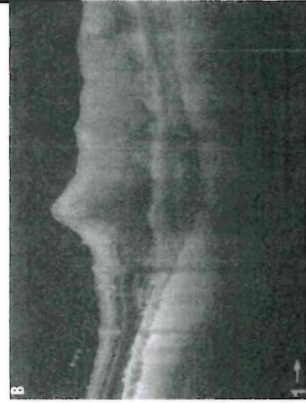

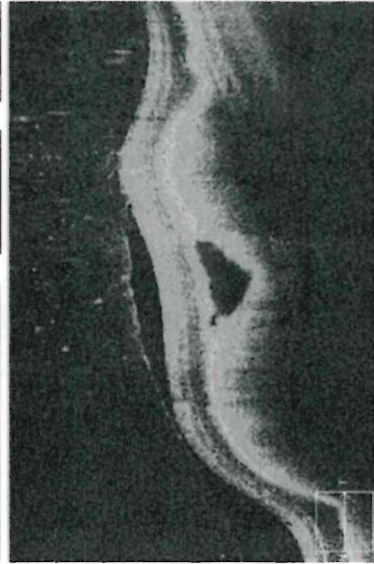

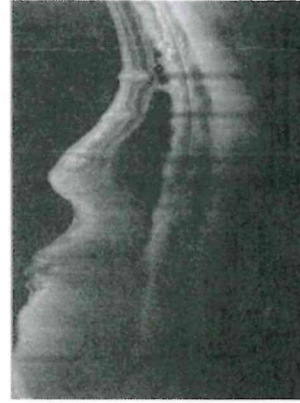

Signore di 55 anni
fondo oculare

Comparsa acuta di
floaters e disturbi
del campo visivo

NOW ESTRATTA

For Acui

from
New

NON ESTRATTA

In few



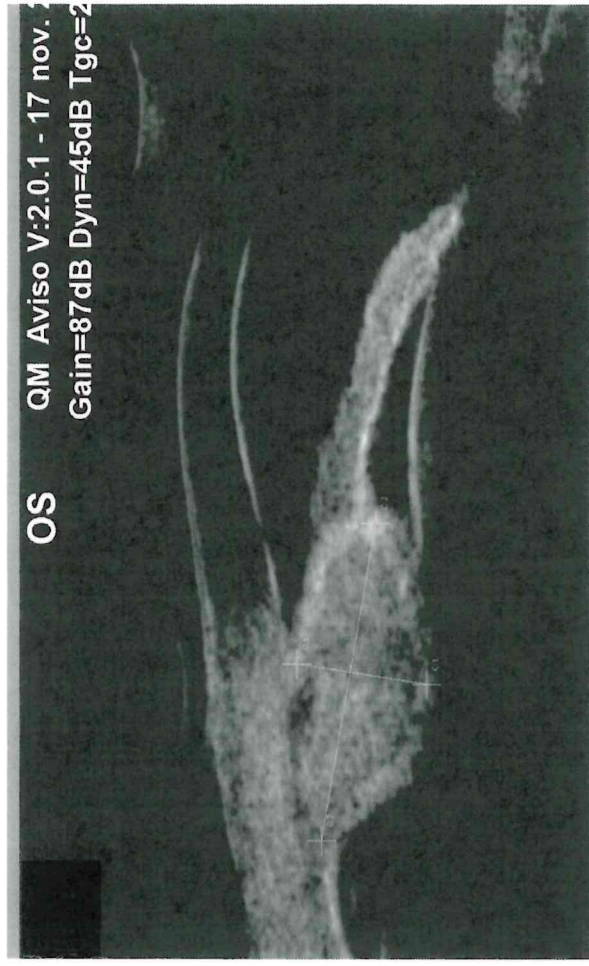

Caso B



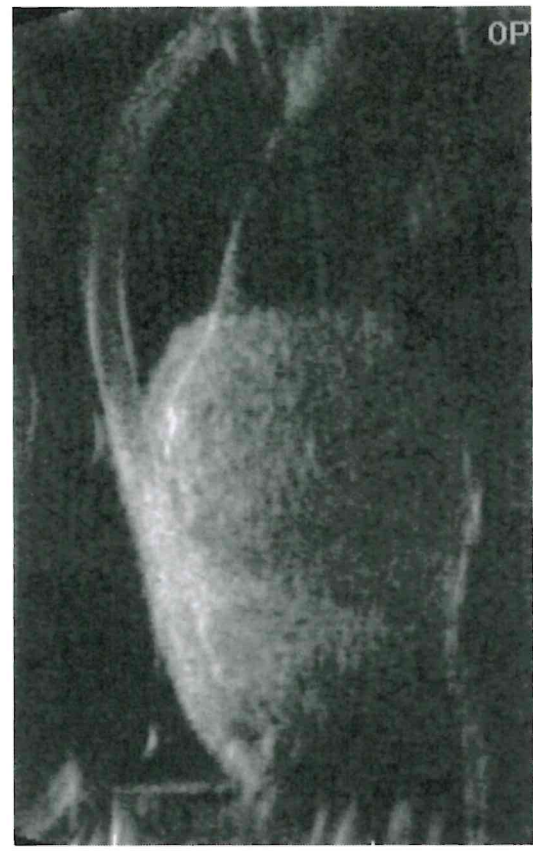

Caso D



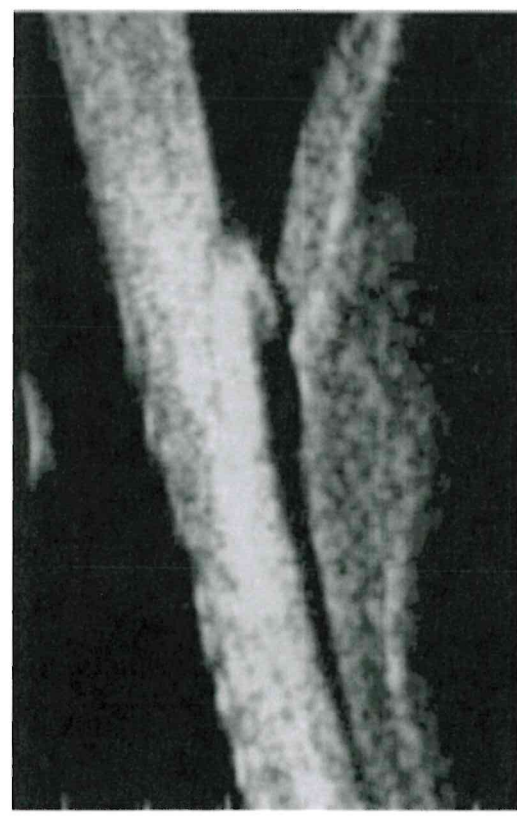

Caso A



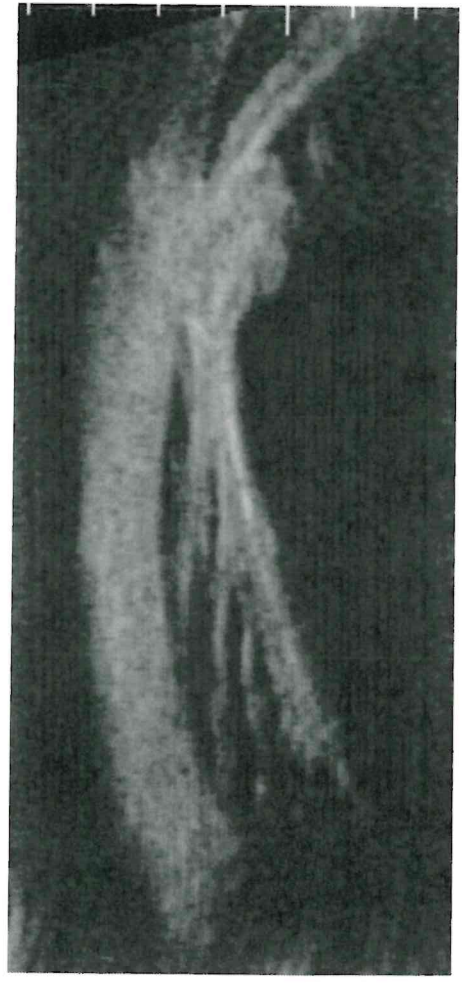

Caso C

Domanda 2

